

\square CASE REPORT \square

Takayasu's Arteritis in a Patient with Crohn's Disease: An Unexpected Association during Infliximab Therapy

Nagaaki Katoh¹, Mayu Kubota¹, Yasuhiro Shimojima¹, Wataru Ishii¹, Masayuki Matsuda¹, Taiji Akamatsu² and Shu-ichi Ikeda¹

Abstract

We report a 20-year-old woman with Crohn's disease (CD) who developed anterior neck pain while being treated with the anti-tumor necrosis factor (TNF)- α monoclonal antibody, infliximab. She showed no symptoms suggestive of active CD except for tenderness along the left common carotid artery with marked increases in serum TNF- α and inflammatory reactions. Based on thickened walls of large vessels with enhancement effects on computed tomography, she was diagnosed as having associated Takayasu's arteritis (TA), which was successfully treated with corticosteroid. Even if CD is controlled by infliximab, other autoimmune disorders, such as TA, may develop as a complication.

Key words: Takayasu's arteritis, Crohn's disease, tumor necrosis factor, infliximab

(Inter Med 49: 179-182, 2010)

(DOI: 10.2169/internalmedicine.49.2491)

Introduction

Crohn's disease (CD) is an autoimmune disorder characterized clinically by recurrent involvement of the gastrointestinal tract, particularly the terminal ileum and colon, and pathologically by granulomatous fibrosing inflammation. CD sometimes accompanies other autoimmune inflammation, such as polyarthritis and uveitis, in which Takayasu's arteritis (TA) is also included (1-15). Inflammatory cytokines, such as tumor necrosis factor (TNF)-α, are considered to play an important role in the pathogenesis of TA as well as CD (16, 17), and the anti-TNF-α therapy has been reported to show beneficial therapeutic effects in both disorders (18-21). Here, we describe a patient with CD, who developed TA while being treated with the anti-TNF-α monoclonal antibody, infliximab. As the activity of CD was being well controlled by infliximab, the appearance of TA was completely unexpected in this patient. We review the literature of TA associated with CD, and focus upon the pathogenesis.

Case Report

A 16-year-old Japanese woman developed continuous watery diarrhea with no precipitating cause or significant family history. She was diagnosed as having CD in our hospital based on characteristic endoscopic findings of the colon, such as the cobblestone appearance and longitudinal ulcer (Fig. 1). CD was well controlled by 5-amimosalicylic acid (5-ASA), prednisolone and azathioprine. Nevertheless, the dose of prednisolone could not be tapered to less than 15 mg/day because of recurrence of CD. At the age of 19 the CD exacerbated soon after reducing the dose of prednisolone to 10 mg/day. The doses of 5-ASA and azathioprine were 3,000 mg/day and 50 mg/day, respectively. She started to receive infliximab at a dose of 5 mg/kg every 8 weeks. As clinical symptoms ascribable to CD quickly improved, prednisolone and azathioprine were tapered off in the subsequent 6 months. At the age of 20 she became aware of anterior neck pain and general malaise with intermittent lowgrade fever approximately 1 month after the 7th administration of infliximab. The dose of 5-ASA was 2,250 mg/day. These symptoms gradually worsened, and she was admitted

Received for publication May 19, 2009; Accepted for publication September 16, 2009

Correspondence to Dr. Masayuki Matsuda, matsuma@shinshu-u.ac.jp

¹Department of Medicine (Neurology and Rheumatology), Shinshu University School of Medicine, Matsumoto and ²Department of Endoscopy, Shinshu University Hospital, Matsumoto

to our hospital.

On admission, physical examination showed cervical tenderness along the left common carotid artery and decreased pulse pressure in the left radial artery. Blood pressure was 98/63 mmHg and 80/0 mmHg in the right and left brachial arteries, respectively. Her body temperature was 36.6°C, and there was no bruit in any part of her body, including the neck and left subclavian area, or abnormal findings in the

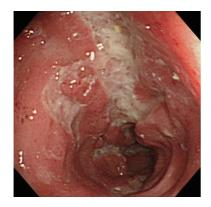

Figure 1. Small-bowel endoscopy demonstrates longitudinal ulcers typical of Crohn's disease.

abdomen and perineal region suggestive of active CD, such as tenderness and accentuated bowel sounds. She had no skin lesions or tender joints. Neurological findings, including fundus oculi, were unremarkable. Routine laboratory tests demonstrated slight anemia (hemoglobin 9.2 g/dL, normal 10.7-15.3 g/dL) with increases in C-reactive protein (CRP, 7.48 mg/dL, normal <0.1 mg/dL), erythrocyte sedimentation rate (ESR, 97 mm/h, normal 3-15 mm/h) and IgG (2,552 mg/dL, normal 870-1,700 mg/dL). Hematology showed normal counts of WBC (5,220/µL, normal 3,040-8,720/µL) but a slight increase in stab cells (11%, normal 0-10%). Serum TNF- α was markedly elevated (25.6 pg/mL, normal 0.6-2.8 pg/mL), while the concentration of infliximab was 3.95 µg/mL. Liver and renal indices and coagulation tests were normal. Autoantibodies, including the rheumatoid factor, anti-nuclear antibody and anti-neutrophil cytoplasmic antibody, were all negative. Chest roentgenogram and electro- and echocardiogram were unremarkable. Computed tomography (CT) demonstrated thickened walls with enhancement effects in the aortic arch (Fig. 2A) and its main branches (Fig. 2B). These findings were absent in other parts of the aorta and large vessels. Ultrasonography in the bilateral carotid arteries showed homogeneous intimal thickening but no obvious increase in blood stream veloci-

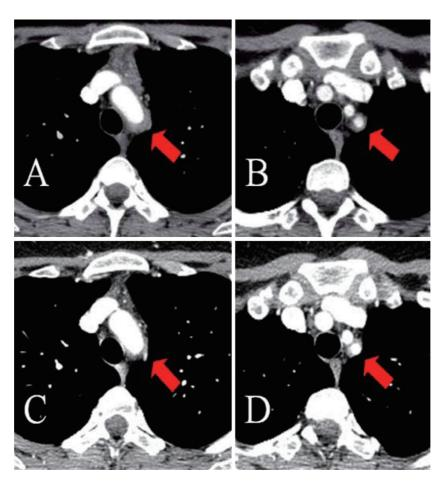

Figure 2. Computed tomography demonstrates thickened walls with enhancement effects in the aortic arch (A, arrow) and left subclavian artery (B, arrow). These findings improved after corticosteroid treatment (C and D, arrows).

Table 1. Clinical Profiles of Reported Cases of Takayasu's Arteritis (TA) Associated with Crohn's Disease (CD)

Report	Sex	Development — of TA	At onset of TA				
			Age	Interval from onset of CD	Activity of CD	Treatment for CD	Treatment for TA
Yassinger, 1976 [1]	F	Postdated	15	3 years	+	CS, SASP	Supportive treatment
Owyang, 1979 [2]	F	Postdated	15	2 years	+	SASP	Aneurysmectomy
Friedman, 1979 [3]	F	Postdated	24	3 years	+	CS, SASP	CS
Lenhoff, 1982 [4]	F	Postdated	24	0	+	CS	CS
Van Elburg, 1992 [5]	F	Antedated	14				CS
Hilario, 1998 [6]	M	Postdated	15	4 years	-	CS, SASP, NSAIDs	CS, AZT
Todini, 1999 [7]	F	Postdated	23	13 years	ND	-	CS*
	F	Postdated	24	2 years	-	CS, SASP	CS, CY
Biagi, 2001 [8]	F	Postdated	22	7 years	-	CS, 5-ASA	CS
	F	Antedated	35				CS
Levitsky, 2002 [9]	F	Postdated	21	8 years	-	CS, SASP	Surgical treatment
Reny, 2003 [10]	F	Postdated	36	4 years	ND	CS	CS
	F	Postdated	34	11 years	ND	CS	CS
	F	Antedated	30				CS
	F	Postdated	44	2 years	ND	CS	CS
Ohta, 2003 [11]	F	Antedated	16				CS
Kettaneh, 2003 [12]	F	ND	34	ND	ND	CS, AZT	CS, AZT
	F	Coincided	49	0	+	CS	CS
De Simone, 2006 [13]	F	Antedated	ND				Percutaneous angioplasty
Baqir, 2007 [14]	F	Postdated	20	1 year	+	ND	ND
Farrant, 2008 [15]	F	Antedated	24	•			-
Present patient	F	Postdated	20	4 years	-	Infliximab	CS

^{*}Immunosuppressive agents were also used, but details are unknown.

NSAIDs: non-steroidal anti-inflammatory drugs, ND: not described

ties. The small intestine was slightly edematous on CT possibly because of CD involvement. There were no abnormal findings either in serological data, such as the anti-EB virus antibody, or on CT suggestive of infection.

Shortly after commencement of prednisolone at a dose of 40 mg/day (0.8 mg/kg), cervical tenderness and fever dramatically improved in parallel with a decrease in CRP and ESR. The difference in systolic blood pressure between the brachial arteries decreased from 18 to 8 mmHg, and CT demonstrated obvious improvement of thickening and enhancement effects (Fig. 2C and D). One month after admission, both infliximab and the human anti-chimeric antibody against it (HACA) were undetectable in serum with an elevated level of TNF- α (13.9 pg/mL). The patient was discharged from our hospital with prednisolone at a dose of 35 mg/day. Both TA and CD have remained in remission with a gradual decrease in the dose of prednisolone over the following 3 months.

Discussion

The present patient showed anterior neck pain and fever with no evidence of infection while being treated with infliximab. On the basis of marked increases in inflammatory reactions, such as CRP and ESR, and CT findings demonstrating thickened walls with enhancement effects, she was diagnosed as having TA according to the classification criteria of the American College of Rheumatology (22). CT did not demonstrate either irreversible stenosis or aneurysmal formation in large vessels, and the difference in systolic blood pressure between the brachial arteries quickly decreased in response to prednisolone. These findings suggest that TA in the present patient occurred in a relatively short

period from onset of disease. Corticosteroid treatment was clearly effective for TA, and its dose has been successfully tapered in the outpatient clinic. We plan to restart the infliximab therapy for CD after reducing the dose of prednisolone to the minimum necessary to control the activity of TA in order to avoid infection.

The most notable point in the present patient is that TA developed during the infliximab therapy for CD. The precise pathogenesis of TA in the present patient remains unclear, but there are 2 possible causes worth consideration. One is an adverse effect of infliximab. A recent report has demonstrated that 132 patients developed vasculitis secondary to TNF-targeting agents, including infliximab (23). In that report, however, approximately 72% of the patients showed involvement of vasculatures localized to the skin, and there was no case of TA. Considering that granulomatous inflammation in TA is in part dependent on TNF as seen in CD (16, 18, 24), and suppression of this cytokine has been reported to show good therapeutic effects in both disorders (18-21), infliximab may be irrelevant to the pathogenesis of TA in the present patient.

The other possible cause of TA is an autoimmune inflammatory mechanism common with CD. With regard to the Th1/Th2 balance both TA and CD are Th1-predominant, and Th1 cytokines play an important role in the pathogenesis of these disorders (25, 26). Clinical details of 21 reported cases of TA associated with CD are summarized in Table 1 (1-15). CD preceded TA in 13 reported cases as seen in the present patient. In these cases TA developed while being treated with corticosteroid, azathioprine and/or disease modifying drugs, such as 5-ASA, irrespective of the activity of CD. To date, no report has described any CD patient showing development of TA during infliximab therapy. According to a re-

CS: corticosteroid, CY: cyclophosphamide, AZT: azathioprine, 5-ASA: 5-aminosalicylic acid, SASP: salicylazosulfapyridine

cent report the clinical outcome of CD patients treated with infliximab depends upon its serum concentration 1.5 to 2 months after administration (27). Disease activity of CD in the present patient was well controlled by infliximab, but this drug was undetectable in serum with a markedly elevated level of TNF-α 2 months after administration. TA sometimes requires a higher dose of infliximab than CD in order to maintain remission (18). In the present patient, therefore, low serum levels of infliximab may have failed to sufficiently suppress an autoimmune inflammatory mechanism leading to the development of TA, such as Th1-skew status. As HACA was negative, low serum levels of this drug in the present patient are probably due to a rapid clearance of immunoglobulin, although the precise mechanisms remain unknown. Increasing the dose of infliximab was considered to be a possible therapeutic option, but this is not yet allowed in Japan.

In summary, insufficient concentrations of infliximab may have allowed TA to develop in the present patient. Infliximab is clearly effective for CD, but other autoimmune disorders, such as TA, occasionally develop even under regular administration of this drug. To avoid overlooking these associated disorders, it is necessary to pay attention to signs and symptoms untypical of CD.

Acknowledgement

This work was supported by a grant from Neuroimmunological Disease Division of the Ministry of Public Health, Labor and Welfare, Japan. The authors are grateful to Mitsubishi Tanabe Pharma Corporation (Osaka, Japan) for measuring the concentration of infliximab and detecting the antibody to it.

References

- Yassinger S, Adelman R, Cantor D, Halsted CH, Bolt RJ. Association of inflammatory bowel disease and large vascular lesions. Gastroenterology 71: 844-846, 1976.
- Owyang C, Miller LJ, Lie JT, Fleming CR. Takayasu's arteritis in Crohn's disease. Gastroenterology 76: 825-828, 1979.
- **3.** Friedman CJ, Tegtmeyer CJ. Crohn's disease associated with Takayasu's arteritis. Dig Dis Sci **24**: 954-958, 1979.
- Lenhoff SJ, Mee AS. Crohn's disease of the colon with Takayasu's arteritis. Postgrad Med J 58: 386-389, 1982.
- Van Elburg RM, Henar EL, Bijleveld CM, Prins TR, Heymans HS. Vascular compromise prior to intestinal manifestations of Crohn's disease in a 14-year-old girl. J Pediatr Gastroenterol Nutr 14: 97-100. 1992.
- 6. Hilàrio MO, Terreri MT, Prismich G, et al. Association of ankylosing spondylitis, Crohn's disease and Takayasu's arteritis in a child. Clin Exp Rheumatol 16: 92-94, 1998.
- Todini AR, Heinzmann MM, Antignani PL, Paiella ML. Association between Takayasu's arteritis and Crohn's disease in two young women: case reports. J Mal Vasc 24: 373-376, 1999.
- **8.** Biagi P, Castro R, Campanella G, Parisi G, Gobbini AR, Vedovini G. Takayasu's arteritis and Crohn's disease: an unusual association. Report on two cases. Dig Liver Dis **33**: 487-491, 2001.
- Levitsky J, Harrison JR, Cohen RD. Crohn's disease and Takayasu's arteritis. J Clin Gastroenterol 34: 454-456, 2002.
- 10. Reny JL, Paul JF, Lefèbvre C, et al. Association of Takayasu's arteritis and Crohn's disease. Results of a study on 44 Takayasu patients and review of the literature. Ann Med Interne (Paris) 154: 85-90, 2003.
- 11. Ohta Y, Ohya Y, Fujii K, et al. Inflammatory diseases associated with Takayasu's arteritis. Angiology 54: 339-344, 2003.
- Kettaneh A, Prevot S, Biaggi A, et al. Hyperthyroidism in two patients with Crohn disease and Takayasu arteritis. Scand J Gastroenterol 38: 901-903, 2003.
- 13. De Simone M, Cioffi U, Quatrini M, et al. Crohn's disease and Takayasu's arteritis: is this association difficult to find out? Minerva Gastroenterol Dietol 52: 441-443, 2006.
- 14. Baqir M, Usman MH, Adenwalla HN, et al. Takayasu's arteritis with skin manifestations in a patient with inflammatory bowel disease: coincidence or concurrence? Clin Rheumatol 26: 996-998, 2007.
- 15. Farrant M, Mason JC, Wong NA, Longman RJ. Takayasu's arteritis following Crohn's disease in a young woman: any evidence for

- a common pathogenesis? World J Gastroenterol 14: 4087-4090, 2008
- 16. Tripathy NK, Gupta PC, Nityanand S. High TNF-alpha and low IL-2 producing T cells characterize active disease in Takayasu's arteritis. Clin Immunol 118: 154-158, 2006.
- Pallone F, Monteleone G. Mechanisms of tissue damage in inflammatory bowel disease. Curr Opin Gastroenterol 17: 307-312, 2001
- 18. Hoffman GS, Merkel PA, Brasington RD, Lenschow DJ, Liang P. Anti-tumor necrosis factor therapy in patients with difficult to treat Takayasu arteritis. Arthritis Rheum 50: 2296-2304, 2004.
- 19. Molloy ES, Langford CA, Clark TM, Gota CE, Hoffman GS. Anti-tumour necrosis factor therapy in patients with refractory Takayasu arteritis: long-term follow-up. Ann Rheum Dis 67: 1567-1569, 2008.
- 20. Targan SR, Hanauer SB, van Deventer SJ, et al. A short-term study of chimeric monoclonal antibody cA2 to tumor necrosis factor alpha for Crohn's disease. Crohn's Disease cA2 Study Group. N Engl J Med 337: 1029-1035, 1997.
- 21. Hanauer SB, Feagan BG, Lichtenstein GR, et al. ACCENT I Study Group. Maintenance infliximab for Crohn's disease: the ACCENT I randomised trial. Lancet 359: 1541-1549, 2002.
- **22.** Arend WP, Michel BA, Bloch DA, et al. The American College of Rheumatology 1990 criteria for the classification of Takayasu arteritis. Arthritis Rheum **33**: 1129-1134, 1990.
- 23. Ramos-Casals M, Brito-Zerón P, Cuadrado MJ, Khamashta MA. Vasculitis induced by tumor necrosis factor-targeted therapies. Curr Rheumatol Rep 10: 442-448, 2008.
- 24. Wakefield AJ, Sankey EA, Dhillon AP, et al. Granulomatous vasculitis in Crohn's disease. Gastroenterology 100: 1279-1287, 1991.
- **25.** Tripathy NK, Chauhan SK, Nityanand S. Cytokine mRNA repertoire of peripheral blood mononuclear cells in Takayasu's arteritis. Clin Exp Immunol **138**: 369-374, 2004.
- 26. Hanauer SB. Inflammatory bowel disease: epidemiology, pathogenesis, and therapeutic opportunities. Inflamm Bowel Dis 12 (Suppl 1): S3-S9, 2006.
- 27. Maser EA, Villela R, Silverberg MS, Greenberg GR. Association of trough serum infliximab to clinical outcome after scheduled maintenance treatment for Crohn's disease. Clin Gastroenterol Hepatol 4: 1248-1254, 2006.