Hepatology Research



Cutaneous sarcoidosis in a chronic hepatitis C patient receiving Peg-IFN and ribavirin therapy

Journal:	Hepatology Research				
Manuscript ID:	HEPRES-12-0539.R3				
Manuscript Type:	Case Report				
Date Submitted by the Author:	n/a				
Complete List of Authors:	Joshita, Satoru; Shinshu University School of Medicine, Department of Medicine Division of Gastroenterology and Hepatology; Iida Municipal Hospital, Department of Gastroenterology Shirahata, Kumiko; Iida Municipal Hospital, Department of General Medicine Yazaki, Yoshikazu; National Hospital Organization, Matsumoto Medical Center, Matsumoto Hospital, Department of Cardiology Okaniwa, Shinji; Iida Municipal Hospital, Department of Gastroenterology Nakamura, Yoshiyuki; Iida Municipal Hospital, Department of Gastroenterology Kimura, Takefumi; Shinshu University School of Medicine, Department of Medicine Division of Gastroenterology and Hepatology; Iida Municipal Hospital, Department of Gastroenterology Noami, Sugiko; Iida Municipal Hospital, Department of Dermatology Horigome, Reiko; Iida Municipal Hospital, Department of Dermatology Yagi, Hikaru; Iida Municipal Hospital, Department of Pathology Yagi, Hikaru; Iida Municipal Hospital, Department of Pathology Yamazaki, Asami; Shinshu University School of Medicine, Department of Medicine Division of Gastroenterology and Hepatology Akahane, Yuki; Shinshu University School of Medicine, Department of Medicine Division of Gastroenterology and Hepatology Umemura, Takeji; Shinshu University School of Medicine, Department of Medicine Division of Gastroenterology and Hepatology Yoshizawa, Kaname; Shinshu University School of Medicine, Department of Medicine Division of Gastroenterology and Hepatology Yoshizawa, Kaname; Shinshu University School of Medicine, Department of Medicine Division of Gastroenterology and Hepatology Yoshizawa, Kaname; Shinshu University School of Medicine, Department of Medicine Division of Gastroenterology and Hepatology Yoshizawa, Kaname; Shinshu University School of Medicine, Department of Medicine Division of Gastroenterology and Hepatology Yaanaka, Eiji; Shinshu University School of Medicine, Department of Medicine Division of Gastroenterology and Hepatology Ota, Masao; Shinshu University School of Medicine, Department of Medicine Division of Gast				
Category:	7. Viral hepatitis, 4. Immunology				

SCHOLARONE[™] Manuscripts

Title

Cutaneous sarcoidosis in a chronic hepatitis C patient receiving Peg-IFN and ribavirin therapy

Satoru Joshita ^{1), 2)}, Kumiko Shirahata ³⁾, Yoshikazu Yazaki ⁴⁾, Shinji Okaniwa ¹⁾, Yoshiyuki Nakamura ¹⁾, Takefumi Kimura ^{1), 2)}, Sugiko Noami ⁵⁾, Reiko Horigome ⁵⁾, Hikaru Yagi ⁶⁾, Nobuo Ito ⁷⁾, Asami Yamazaki ²⁾, Yuki Akahane ²⁾, Takeji Umemura ²⁾, Kaname Yoshizawa ^{2), 8)}, Eiji Tanaka ²⁾, Masao Ota ⁹⁾

- 1) Department of Gastroenterology, lida Municipal Hospital, lida, Japan
- 2) Department of Medicine, Division of Gastroenterology and Hepatology, Shinshu University School of Medicine, Matsumoto, Japan
- 3) Department of General Medicine, lida Municipal Hospital, lida, Japan
- Department of Cardiology, National Hospital Organization, Matsumoto Medical Center, Matsumoto Hospital, Matsumoto, Japan
- 5) Department of Dermatology, lida Municipal Hospital, lida, Japan
- 6) Department of Respiratory Medicine, Iida Municipal Hospital, Iida, Japan

- 7) Department of Pathology, lida Municipal Hospital, lida, Japan
- Department of Gastroenterology, National Hospital Organization, Shinshu Ueda Medical Center, Ueda, Japan
- Department of Legal Medicine, Shinshu University School of Medicine, Matsumoto, Japan

Running Titile: Sarcoidosis associated with Peg-IFN and RBV

Corresponding author: Satoru Joshita M.D., Ph.D., Department of Medicine, Division of Gastroenterology and Hepatology, Shinshu University School of Medicine, 3-1-1 Asahi, Matsumoto, 390-8621, Japan

E-mail: joshita@shinshu-u.ac.jp

Tel.: +81-263-37-2634

Fax: +81-263-32-9412

Abstract

A 61-year-old Japanese woman suffered from a small, painful, subcutaneous nodule on the sole of her foot that was 10mm across in diameter during pegylated interferon (Peg-IFN) and ribavirin (RBV) combination therapy for chronic hepatitis C. Skin biopsy revealed multiple noncaseating granulomas composed of epithelioid histiocytes with multinucleate giant cells, which was consistent with sarcoidosis. Ophthalmologic examination revealed uveitis. Thoracic computed tomography (CT) showed multiple bilateral hilar lymphadenopathies and a diffuse micronodular interstitial pattern of the lungs. Genetic indicated analysis probable homozygous haplotype of а A*02:01-C*15:02-B*51:01-DRB1*16:02-DQB1*05:02 in leukocyte human antigen regions. The patient was observed carefully without any additional medication since no significant systemic symptoms were noted. Combination therapy was continued for 2 months afterwards. She was asymptomatic for over three years of follow up, and repeated hematological and biological investigations and chest CT showed improvement. In conclusion, clinicians should bear sarcoidosis in mind as a complication during Peg-IFN and RBV combination therapy. They should also be aware of the usually good prognosis of Peg-IFN-induced cutaneous sarcoidosis in order not to prematurely discontinue a treatment necessary for liver disease; maintenance of Peg-IFN treatment may be advised with careful follow-up.

Keywords: pegylated interferon, ribavirin, sarcoidosis, human leukocyte antigen

.ed interferon, .

 $\mathbf{5}$

Introduction

Pegylated interferon (Peg-IFN) in combination with ribavirin (RBV) is the current standard of care for patients with chronic hepatitis C genotype 2, with the addition of a protease inhibitor for the treatment of genotype 1^{1, 2}. Side effects are observed in almost 80 percent of patients treated with combination therapy ¹ over the course of treatment, and the appearance of various skin conditions, such as eczematous and lichenoid eruptions and psoriasis, have been reported ³. Cutaneous sarcoidosis in varying manifestations has also been reported to develop due to Peg-IFN and RBV combination therapy ⁴⁻¹¹.

Sarcoidosis is a multisystem granulomatous disorder characterized by the presence of noncaseating granulomas in tissues. It typically appears in young to middle-aged women, but can affect both sexes and all age groups ¹². Although the etiology of sarcoidosis remains uncertain, it is known that highly-polarized type 1 helper T (Th1) cells differentiated from activated CD4+ cells produce excessive interleukin-2 and interferon- γ , thus activating macrophages and leading to the formation of granulomas ¹³. The disease is currently thought to be triggered by various genetic and environmental factors, and evidence of familial and ethnic clustering suggests the existence of a genetic predisposition to sarcoidosis ¹⁴. Attempts to identify sarcoidosis

The Japan Society of Hepatology, Tokyo, Japan

susceptibility genes have focused on those residing in the major histocompatibility complex (MHC), and particularly the human leukocyte antigen (HLA) genes ¹³.

We herein describe a patient with an extremely rare homozygous HLA genotype who became complicated with cutaneous sarcoidosis during Peg-IFN and RBV therapy.

Case report

A 61-year-old Japanese woman was referred to our hospital by her primary care physician for treatment of hepatitis C virus (HCV) infection. She was suspected to have contracted HCV (genotype 1b) by a blood transfusion during childbirth 24 years prior. Serum HCV RNA was 5.2 log IU/mL, and serum aspartate aminotransferase (AST) and alanine aminotransferase (ALT) had both been consistently greater than 30 IU/L. Chronic hepatitis was histologically proven by liver tissue biopsy, which indicated scores of 3 for portal-portal bridging necrosis, portal inflammation, and fibrosis and scores of 1 for intralobular degeneration and focal necrosis, according to Knodell hepatitis activity index (HAI) classification ¹⁵. Her single nucleotide polymorphism (SNP) of interleukin 28B at rs8099917¹⁶ was T/T. She neither smoked nor habitually consumed alcohol. No history or findings of dermatological, pulmonary, or autoimmune diseases were noted. A chest X-ray before treatment showed no abnormal findings (Figure 1a).

Combination therapy was started with regular doses of Peg-IFN α2b at 80µg s.c. once weekly and RBV at 600 mg/day p.o. (MSD. KK, Tokyo, Japan). Serum HCV RNA became undetectable in a TaqMan assay 12 weeks after the initiation of therapy. She showed occasional mild hematopenia without dose reductions of Peg-IFN or RBV. Ten months after treatment commencement, the patient complained of a small, painful subcutaneous nodule on the sole of her foot that was 10mm across in diameter (Figure 2). Combination therapy was continued for 2 months afterwards as no systemic symptoms were detected under close monitoring.

Skin biopsy of the nodule revealed multiple noncaseating granulomas composed of a compact aggregate of irregularly epithelioid histiocytes with multinucleated giant cells (**Figure 3**). Specific stains showed no evidence of bacterial, fungal, or mycobacterial organisms. Biopsy findings were interpreted as consistent with sarcoidosis, although the skin lesion disappeared around the

time of biopsy. Further examination was performed to evaluate systemic involvement. Laboratory studies demonstrated moderate leukocytopenia (2,800/µL), elevated lysozyme (10.5 µg/mL; normal range: 5.0 to 10.2 µg/mL), and normal angiotensin-converting enzyme (16.9 U/mL; normal range: 8.3 to 21.4 U/mL) and serum calcium (9.1 mEq/L). Her tuberculin skin test was negative, but ophthalmologic examination revealed uveitis. A chest X-ray (Figure 1b) and thoracic CT taken 2 months after combination therapy showed multiple bilateral, paratracheal, subcarinal, and hilar adenopathies (Figure 1d) and a diffuse micronodular interstitial pattern of the lungs (Figure 1e). Transbronchial lung biopsy revealed the presence of multiple noncaseating granulomas with multinucleated giant cells (Figure 4). The bronchoalveolar lavage fluid level of lymphocytes was elevated at 38.7% compared with macrophages (56.3%) and neutrocytes (5.0%) in a total cell density of 1.67 ×10⁵/mm³. An increased ratio of CD4 / CD8 cells of 2.33 was noted. Based on these findings, the patient was diagnosed as having sarcoidosis. She was observed carefully without any additional medication since no significant systemic symptoms were noted. A chest CT taken 20 months after combination therapy showed improvement (Figure 1f and 1g). She was also asymptomatic for over 3 years of follow-up, and

repeated hematological and biological investigations showed no exacerbation. A chest X-ray taken 40 months after combination therapy depicted no bilateral hilar lymphadenopathies (Figure 1c). She also achieved a sustained virological response.

Genotyping of the HLA and microsatellite markers in the HLA region

After obtaining informed consent, genomic DNA was extracted from peripheral blood using either the QuickGene-800 kit (FUJIFILM, Tokyo, Japan) or a standard phenol-chloroform method. HLA genotypes were determined by a Luminex multi-analyzer profiling system with a LAB type® SSO One Lambda typing kit (One Lambda, Inc. Canoga Park, CA). Additional polymerase chain reaction sequence-specific primers for SBT reactions were employed to determine high-resolution alleles. Determination of the number of repeat units in the 23 microsatellites (*D6S210, D6S265, C5-2-7, C3-2-11, C4-2-7, C2-4-4, C2-2-2, C1-3-1, C1-2-5, C1-4-1, MIB, MICA, C1-2A, TNFA, TNFD, D6S273, D6S2924, D6S2919, D6S2888, D6S2886, DQCAR, D6S2445, and M2-2-22)* in the HLA region was performed as described in a previous report ^{17, 18}.

The patient's HLA genotype was A*02:01/02:01, B*51:01/51:01,

C*15:02/15:02, DRB1*16:02/16:02, and DQB1*05:02/05:02. As such, she was considered to be homozygous for the haplotype A*02:01-C*15:02-B*51:01-DRB1*16:02-DQB1*05:02. The frequency of this haplotype is 0.012% and very rare in a Japanese population. The alleles in all microsatellite loci were homozygous.

Genotyping of the IL-28B SNP (rs8099917) and BTNL2- SNP (rs2076530)

The patient was genotyped for *IL-28* (rs8099917) and *BTNL2* (rs 2076530) polymorphisms using an SNP Genotyping Kit (Applied Biosystems, Tokyo, Japan), as previously reported ¹⁹. The polymerase chain reaction was performed with a TaqMan Assay for Real-Time PCR (7500 Real Time PCR System; Applied Biosystems) following the manufacturer's instructions.

The patient's *IL-28* (rs8099917) allele was T/T and her *BTNL2* (rs2076530) allele was A/A.

Discussion

Peg-IFN and RBV therapy has numerous reported side effects that include hematologic disorders, flu-like symptoms, neuropsychiatric disturbances,

ophthalmologic disorders, glucose metabolism disruption, autoimmune disease exacerbation, dermatologic complications, hair loss, thyroid dysfunction ¹, and even interstitial pneumonia in rare instances ²⁰; almost all of which can be managed with supportive care. Sarcoidosis induced by combination therapy is also considered to be a comparatively rare complication, for which the highest annual incidence has been observed in northern European countries (5 to 40 cases per 100, 000 people). The annual incidence in Japan ranges from 1 to 2 cases per 100,000 people ²¹. The mechanism of Peg-IFN/RBV-related sarcoidosis remains elusive, but is believed to be related to pathophysiological and immunomodulatory causes. One possible mechanism is that interferon promotes cytokine synthesis by macrophage activation and the development and enhancement of Th1-mediated responses. Persistent HCV infection induces chronic liver damage through a Th1 immune type of response, and the antigenicity and viral persistence seen in chronic HCV infection may serve as a trigger for the development of clinical sarcoidosis in susceptible individuals, which is exacerbated by the exogenous use of INF-alpha^{22, 23}. In addition, RBV has the ability to inhibit viral RNA replication, and might contribute to the pathogenesis of sarcoidosis by inhibiting the production of Th2 type cytokines by

Hepatology Research

12

shifting the balance towards a Th1 response ²⁴. However, RBV may act solely as a facilitator in Peg-IFN/RBV-related sarcoidosis induction because no such cases have been reported for RBV monotherapy ^{9, 25}.

A total of 8 known cases complicated with cutaneous sarcoidosis during Peg-IFN and RBV combination therapy have been reported to date ⁴⁻¹¹, but with no definite associations made with regards to age, gender, onset of sarcoidosis, or type of Peg-IFN (Table 1). Six cases ^{5-8, 11} were described as cutaneous sarcoidosis without systemic lesions. Pulmonary disease accounts for the majority of the morbidity and mortality associated with primary sarcoidosis ²⁶. Three cases, including ours, were of cutaneous lesions with pulmonary disease^{4,} ⁹. Since cutaneous sarcoidosis leads to physical impairment in only a minority of patients and is not life threatening, additional treatment is generally only indicated by considering the risks and benefits of treatment for patients with symptomatic, ulcerating, or progressively worsening skin disease. All reported sarcoidosis cases, along with ours, showed an improvement in disease activity within several months of finishing or discontinuing Peg-IFN and RBV therapy without immune-modulation therapy.

It is well established that sarcoidosis is associated with HLA class II

genes, especially HLA-DRB1 and HLA-DQB1, in several ethnic groups ²⁷⁻³⁰. In Japanese sarcoidosis patients, a strong association with the HLA-DRB1* 08 allele has been reported ²⁷. This is the first study to investigate HLA genotype in a patient with cutaneous sarcoidosis induced by Peg-IFN and RBV combination therapy. Interestingly, our patient showed no previously reported susceptibility HLA genotypes or haplotypes ^{28, 31}. However, she had an extremely rare HLA haplotype (*A*02:01-C*15:02-B*51:01-DRB1*16:02- DQB1*05:02*) present in only 0.012% of the Japanese population. Moreover, she appeared to have a homogeneous HLA haplotype from the results of microsatellite and HLA genotyping, which is estimated to exist at a frequency of 1.4×10⁻⁶% in Japan.

Recently, a single nucleotide polymorphism within the butyrophilin-like 2 gene (*BTNL2*) at rs2076530 has been implicated as a risk factor for sarcoidosis ³². Located only 170 kb from the *HLA-DRB1* gene telomerically on chromosome 6, *BTNL2* is a member of the immunoglobulin superfamily with suspected costimulatory activities in T-cell activation on the basis of its amino acid homology with B7 molecules ³³. The G/A transition of rs2076530 causes premature truncation of the protein, which disrupts membrane localization and downregulation of activated T cells (Th1) ³⁴. As our analysis revealed the A/A

homozygote of the *BTNL2* rs2076530 polymorphism, the truncated protein caused by the rs2076530A allele may have led to an increased risk of sarcoidosis in this patient.

In conclusion, clinicians should bear sarcoidosis in mind as a complication during Peg-IFN and RBV combination therapy. They should also be aware of the usually good prognosis of Peg-IFN-induced cutaneous sarcoidosis in order not to prematurely discontinue a necessary treatment for liver disease. Maintenance of Peg-IFN treatment in such patients may be advised with careful follow-up.

Acknowledgements

We thank Trevor Ralph for his English editorial assistance.

Authors' disclosures of potential conflicts of interest

The authors indicated no potential conflicts of interest.

Table 1: Published cases of complicating cutaneous sarcoidosis in Peg-IFN and ribavirin combination therapy in English

literature

Case	Age (yrs)	Gender	Genotype	Type of Peg-IFN	Peg-IFN (µg/week)	Ribavirin (mg/day)	Duration (weeks)	Onset (weeks)	Other sites of involvement	Therapy	Result
1 ⁴	63	Male	2	α2a	135	800	48	45	lung	observation	resolved
2 ⁵	55	Male	1b	α2a	150	1,200	48	40	-	observation	resolved
3 ⁶	44	Male	1a	α2b	1.5 µg/kg	1,000	48	40	-	observation	resolved
4 ⁷	59	Female	2 and 4	α2a	180	800	48	52 *	-	topical steroids	resolved
5 ⁸	60	Female	1	α2a	180	800	24	24	-	discontinuation	resolved
6 ⁹	47	Female	N.D.	α	N.D.	N.D.	48	40	-	observation	resolved
7 ¹⁰	53	Female	N.D.	α	N.D.	N.D.	N.D.	N.D.	-	observation	resolved
8 ¹¹	54	Female	N.D.	α	1.4 µg/kg	1,000	N.D.	16	lung	observation	resolved
Our case	61	Female	1b	α2b	80	600	48	40	lung, uveitis	observation	resolved

Abbreviations: N.D., not described; *, onset after Peg-IFN and RBV combination therapy

References

- 1 Manns MP, McHutchison JG, Gordon SC *et al.* Peginterferon alfa-2b plus ribavirin compared with interferon alfa-2b plus ribavirin for initial treatment of chronic hepatitis C: a randomised trial. *Lancet* 2001; **358**: 958-65.
- 2 Ghany MG, Nelson DR, Strader DB, Thomas DL, Seeff LB. An update on treatment of genotype 1 chronic hepatitis C virus infection: 2011 practice guideline by the American Association for the Study of Liver Diseases. *Hepatology* 2011; **54**: 1433-44.
- 3 Sidhu-Malik NK, Kaplan AL. Multiple fixed drug eruption with interferon/ribavirin combination therapy for hepatitis C virus infection. J Drugs Dermatol 2003; 2: 570-3.
- 4 Hurst EA, Mauro T. Sarcoidosis associated with pegylated interferon alfa and ribavirin treatment for chronic hepatitis C: a case report and review of the literature. *Arch Dermatol* 2005; **141**: 865-8.
- 5 Lopez V, Molina I, Monteagudo C, Jorda E. Cutaneous sarcoidosis developing after treatment with pegylated interferon and ribavirin: a new case and review of the literature. *Int J Dermatol* 2011; **50**: 287-91.
- 6 Martins EV, Gaburri AK, Gaburri D, Sementilli A. Cutaneous Sarcoidosis: An Uncommon Side Effect of Pegylated Interferon and Ribavirin Use for

 $1 \ 7$

Chronic Hepatitis C. Case Rep Gastroenterol 2009; 3: 366-71.

- Perez-Gala S, Delgado-Jimenez Y, Goiriz R, Fernandez-Herrera J, Fraga J, Garcia-Diez A. Cutaneous sarcoidosis limited to scars following pegylated interferon alfa and ribavirin therapy in a patient with chronic hepatitis C. *J Eur Acad Dermatol Venereol* 2007; **21**: 393-4.
- Rodriguez-Lojo R, Almagro M, Barja JM *et al.* Subcutaneous Sarcoidosis
 during Pegylated Interferon Alfa and Ribavirin Treatment for Chronic
 Hepatitis C. *Dermatol Res Pract* 2010; **2010**: 230417.
- 9 Rogers CJ, Romagosa R, Vincek V. Cutaneous sarcoidosis associated with pegylated interferon alfa and ribavirin therapy in a patient with chronic hepatitis C. *J Am Acad Dermatol* 2004; **50**: 649-50.
- 10 Shinohara MM, Davis C, Olerud J. Concurrent antiphospholipid syndrome and cutaneous [corrected] sarcoidosis due to interferon alfa and ribavirin treatment for hepatitis C. *J Drugs Dermatol* 2009; **8**: 870-2.
- Wendling J, Descamps V, Grossin M *et al.* Sarcoidosis during combined interferon alfa and ribavirin therapy in 2 patients with chronic hepatitis C.
 Arch Dermatol 2002; **138**: 546-7.
- 12 Baughman RP, Lower EE, du Bois RM. Sarcoidosis. *Lancet* 2003; **361**:

1111-8.

- 13 Chen ES, Moller DR. Sarcoidosis--scientific progress and clinical challenges. *Nat Rev Rheumatol* 2011; **7**: 457-67.
- 14 Rybicki BA, Harrington D, Major M *et al.* Heterogeneity of familial risk in sarcoidosis. *Genet Epidemiol* 1996; **13**: 23-33.
- 15 Knodell RG, Ishak KG, Black WC *et al.* Formulation and application of a numerical scoring system for assessing histological activity in asymptomatic chronic active hepatitis. *Hepatology* 1981; **1**: 431-5.
- 16 Tanaka Y, Nishida N, Sugiyama M *et al.* Genome-wide association of IL28B with response to pegylated interferon-alpha and ribavirin therapy for chronic hepatitis C. *Nat Genet* 2009; **41**: 1105-9.
- 17 Ota M, Katsuyama Y, Hamano H *et al.* Two critical genes (HLA-DRB1 and ABCF1)in the HLA region are associated with the susceptibility to autoimmune pancreatitis. *Immunogenetics* 2007; **59**: 45-52.
- Joshita S, Umemura T, Yoshizawa K, Katsuyama Y, Tanaka E, Ota M.
 A2BP1 as a novel susceptible gene for primary biliary cirrhosis in
 Japanese patients. *Hum Immunol* 2010; **71**: 520-4.
- 19 Joshita S, Umemura T, Katsuyama Y et al. Association of IL28B gene

 $1 \ 9$

polymorphism with development of hepatocellular carcinoma in Japanese patients with chronic hepatitis C virus infection. *Hum Immunol* 2012; **73**: 298-300.

- Ichikawa-Yamada Y, Joshita S, Tsukahara Y *et al.* Early detection of
 interstitial pneumonia by monitoring KL-6 in a chronic hepatitis C patient
 undergoing pegylated interferon and ribavirin therapy. *Hepatol Res* 2011;
 41: 904-9.
- 21 Iannuzzi MC, Rybicki BA, Teirstein AS. Sarcoidosis. N Engl J Med 2007;
 357: 2153-65.
- 22 Banchereau J, Pascual V, Palucka AK. Autoimmunity through cytokine-induced dendritic cell activation. *Immunity* 2004; **20**: 539-50.
- Jadali Z. Dermatologic manifestations of hepatitis C infection and the effect of interferon therapy: a literature review. *Arch Iran Med* 2012; 15: 43-8.
- Ning Q, Brown D, Parodo J *et al.* Ribavirin inhibits viral-induced
 macrophage production of TNF, IL-1, the procoagulant fgl2
 prothrombinase and preserves Th1 cytokine production but inhibits Th2
 cytokine response. *J Immunol* 1998; **160**: 3487-93.

- 25 Cogrel O, Doutre MS, Marliere V, Beylot-Barry M, Couzigou P, Beylot C. Cutaneous sarcoidosis during interferon alfa and ribavirin treatment of hepatitis C virus infection: two cases. *Br J Dermatol* 2002; **146**: 320-4.
- Baughman RP. Pulmonary sarcoidosis. *Clin Chest Med* 2004; **25**: 521-30,
 vi.
- Ishihara M, Ohno S, Ishida T *et al.* Molecular genetic studies of HLA class
 II alleles in sarcoidosis. *Tissue Antigens* 1994; **43**: 238-41.

Sato H, Woodhead FA, Ahmad T *et al.* Sarcoidosis HLA class II genotyping distinguishes differences of clinical phenotype across ethnic groups. *Hum Mol Genet* 2010; **19**: 4100-11.

- 29 Foley PJ, McGrath DS, Puscinska E *et al.* Human leukocyte antigen-DRB1 position 11 residues are a common protective marker for sarcoidosis. *Am J Respir Cell Mol Biol* 2001; 25: 272-7.
- 30 Rossman MD, Thompson B, Frederick M *et al.* HLA-DRB1*1101: a significant risk factor for sarcoidosis in blacks and whites. *Am J Hum Genet* 2003; **73**: 720-35.
- 31 Naruse TK, Matsuzawa Y, Ota M *et al.* HLA-DQB1*0601 is primarily associated with the susceptibility to cardiac sarcoidosis. *Tissue Antigens*

The Japan Society of Hepatology, Tokyo, Japan

2000; 56: 52-7.

- 32 Valentonyte R, Hampe J, Huse K *et al.* Sarcoidosis is associated with a truncating splice site mutation in BTNL2. *Nat Genet* 2005; **37**: 357-64.
- Rhodes DA, Stammers M, Malcherek G, Beck S, Trowsdale J. The cluster of BTN genes in the extended major histocompatibility complex.
 Genomics 2001; **71**: 351-62.
- 34 Nguyen T, Liu XK, Zhang Y, Dong C. BTNL2, a butyrophilin-like molecule that functions to inhibit T cell activation. *J Immunol* 2006; **176**: 7354-60.



Figure Legends

Figure 1. Chest X-ray before combination therapy showed no abnormal findings

- (a). Chest X-ray taken 2 months after combination therapy showed bilateral hilar lymphoadenopathies (white arrowheads) (b). Thoracic computed tomography (CT) taken at the same time clearly showed multiple bilateral, paratracheal, subcarinal, and hilar adenopathies (d) and a diffuse micronodular interstitial pattern of the lungs (e). Thoracic CT taken 20 months after combination therapy indicated improvement bilateral hilar of (f) and interstitial (g) lymphadenopathies. Chest X-ray taken 40 months after combination therapy depicted improvement of bilateral hilar lymphadenopathies (C).
- Figure 2. The patient developed a small, painful subcutaneous nodule (black circle) on the sole of her foot that was 10mm across in diameter 10 months after the initiation of therapy. The patient had no complaints about the sole of her foot before treatment.
- Figure 3. Skin biopsy revealed multiple noncaseating granulomas composed of a compact aggregate of irregularly arranged epithelioid histiocytes

 $2\ 3$

with multinucleated giant cells (Hematoxylin and Eosin staining ×100).

Figure 4. Transbronchial lung biopsy revealed the presence of multiple noncaseating granulomas with multinucleated giant cells (Hematoxylin and Eosin staining ×200).

, bytin and Ec

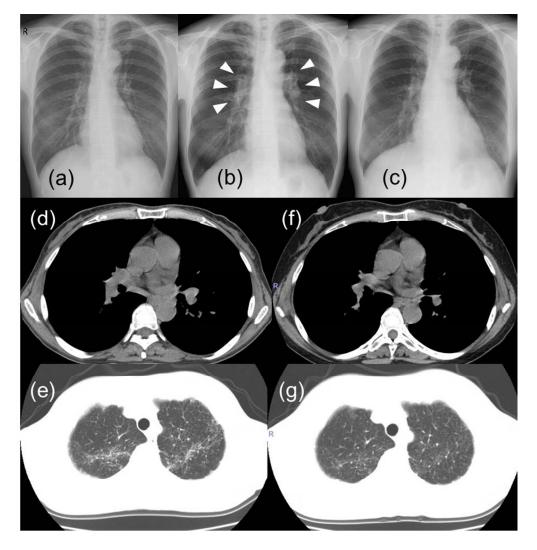

Chest X-ray before combination therapy showed no abnormal findings (a). Chest X-ray taken 2 months after combination therapy showed bilateral hilar lymphoadenopathies (white arrowheads) (b). Thoracic computed tomography (CT) taken at the same time clearly showed multiple bilateral, paratracheal, subcarinal, and hilar adenopathies (d) and a diffuse micronodular interstitial pattern of the lungs (e). Thoracic CT taken 20 months after combination therapy indicated improvement of bilateral hilar (f) and interstitial (g) lymphadenopathies. Chest X-ray taken 40 months after combination therapy depicted improvement of bilateral hilar lymphadenopathies (c). 151x155mm (150 x 150 DPI)

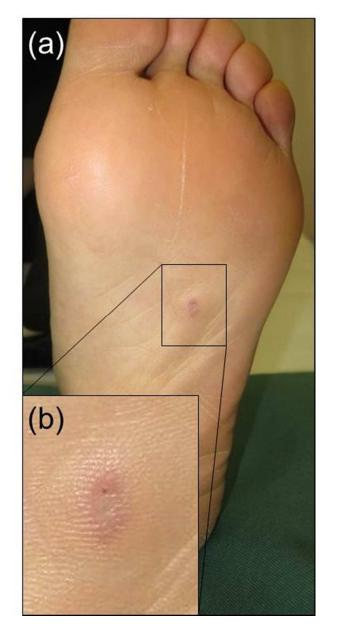

The patient developed a small, painful subcutaneous nodule (black circle) on the sole of her foot that was 10mm across in diameter 10 months after the initiation of therapy. The patient had no complaints about the sole of her foot before treatment. $67 \times 128 \text{mm} (150 \times 150 \text{ DPI})$

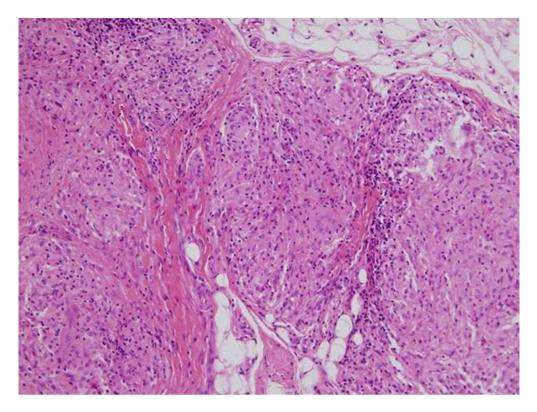

Skin biopsy revealed multiple noncaseating granulomas composed of a compact aggregate of irregularly arranged epithelioid histiocytes with multinucleated giant cells (Hematoxylin and Eosin staining \times 100). 105x79mm (150 x 150 DPI)



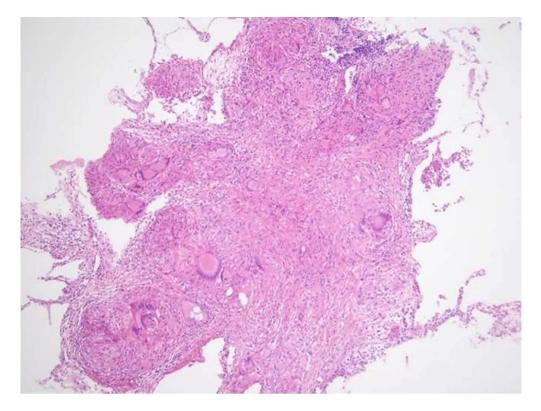

Transbronchial lung biopsy revealed the presence of multiple noncaseating granulomas with multinucleated giant cells (Hematoxylin and Eosin staining $\times 200$). 112x84mm (150 x 150 DPI)

